

RESEARCH PAPER

OPEN ACCESS

Assessment of clove oil and Benzocaine Anaesthesia on Haematological and Histopathological profile of *Haludaria fasciata*

Baiju A. Padiyoor^{*1}, F. G. Benno Pereira², V. Jayaprakas³

¹Department of Aquatic Biology and Fisheries, University of Kerala, Trivandrum, Kerala, India ²Department of Zoology, University of Kerala, Trivandrum, Kerala, India

^sAmity Institute of Marine Science and Technology, Amity University, Noida, Uttar Pradesh, India

Article published on April 23, 2017

Key words: Blood profile, Histology, Melon barb, Stress response, Optimal dose

Abstract

Transportation of live fish is a stressful procedure. Present study assesses the optimal concentration and the degree of effectiveness of clove oil and benzocaine as anaesthetics separately for stress reduced transportation of *Haludaria fasciata*. Study contributes the knowledge on some aspects of stress research include the detection of histological and haematological alteration as a biomarkers for evaluating degree of pollution or toxic effect with the environment of an organism. The effects anaesthetics revealed at some stages (10 min and 24 hr) of experiment. Histology of gills and liver; and haematological parameters included the erythrocyte count (RBC), leukocyte count (Leuko,TC), haemoglobin concentration (Hb), haematocrit (PCV – Packed Cell Volume) as well as mean erythrocyte volume (MCV), mean corpuscular haemoglobin (MCH) and mean corpuscular haemoglobin concentration (MCHC) were assessed for determine the effect of clove oil and banzocaine on *H. fasciatus* and compared with nonanaesthetised control group. Both the anaesthetics do not cause to irreversible damage in the test fishes. The effects of benzocaine on fish were comparatively higher than clove oil treatments. The degree of alteration may due to the defensive response with additives in external environment. The obtained result shows that the optimal dose of clove oil (50 µl) and benzocaine (30 µl) anaesthesia are effective, safe and recommended as suitable anaesthetics for the transportation of *H. fasciatus*.

*Corresponding Author: Baiju A. Padiyoor 🖂 baijupadiyoor@gmail.com

Introduction

Anesthesia is, by definition, a biological reversible state induced by an external agent, which results in the partial or complete loss of sensation or loss of voluntary neuromotor control, through chemical or nonchemical means (Summerfelt and Smith, 1990). Anesthesia is frequently applied in aquaculture being a valuable tool that helps to minimize fish stress and prevent physical injuries to fish while handling and transportation. However, the type of anaesthetics, the dosage and period of exposure may leads to alterations in blood profile of the fish andcan reflectgill and liver tissues and they are used as stress indicators (Velisek and Svobodova 2004; Bolasina 2006; Hoseini and Ghelichpour 2011; Hoseini et al., 2011; Velisek et al., 2011). These can provide important information about the internal environment of an organism.

Histological changes observed in a study, widely used as the biomarkers for assessing the health (Meyers and Hendricks, 1985), immune response (Khoshnood et al., 2010), degree of pollution and toxicity of contaminants. Histopathological examination also monitors the surrounding environment of an organism. Fish haematology has gained great academic and scientific interest because of its applicability in evaluating the physiological status of fish. Haematological profiles are commonly used for the estimation of anaesthetic effect than other commonly used parameters (Iwama et al., 1989; Velisek and Svobodova 2004a,b; Velisek et al., 2005a,b, 2006, 2007, 2009, 2011; Kristan et al., 2012). Haematological indices are responding quickly to changes with respect to a variety of anaesthetics and their dosage and to the environmental changes (Atkinson and Judd, 1987; Atamanalp and Yanik, 2003; Anver Celik 2004; Velisek et al., 2005a,b, 2006, 2007, 2009, 2011; Kristan et al., 2012).

In the present study, we estimate the impact of popularly used clove oil and benzocaine anaesthesia on haematological and histological profile and their optimal concentration as anaesthetics during the simulated transportation of an endemic freshwater fish Haludaria fasciata (Puntius fasciatus). H. fasciata popularly known as the Melon barb, occurring in the rivers flowing through the Western Ghats region of India. Histology of gills and liver and haematological parameters were used to assess the effects of anaesthetics. The indices used to evaluate the haematological profile included the erythrocyte count (Red Blood Cell - RBC) (Blaxhall and Daisley, 1973; Atamanap et al., 2002), leukocyte count (Total Platelets Count - TC) (Blaxhall and Daisley, 1973; Atamanalp et al., 2002), haemoglobin concentration (Hb) (Kocabatmaz and Ekingen, 1984), haematocrit (Packed Cell Volume- PCV) (Schalm et al., 1975) as well as mean erythrocyte volume (MCV), mean corpuscular haemoglobin concentration (MCHC), and mean corpuscular haemoglobin (MCH) (Reddy and Bashamohideen, 1989).

Materials and methods

Melon barb; *H. fasciata* (4.2 \pm 0.2 cm and 1.3 \pm 0.3 g) were collected from Valapattanam River, Kerala, India and their tributaries and acclimatized for captive condition for two weeks and the fishes were placed in glass aquaria (60×30×30 cm). Proper aeration was provided to each aquarium. Fish were fed with commercial pellet feed at twice a day. Unused food and metabolic wastes were discharged through siphon every day. Feeding was stopped 24 h before the experiment (Hicks, 1989).Temperature (27.0 \pm 0.5°C), pH (7.0 \pm 0.3), dissolved oxygen (6.50 \pm 0.5 mgL⁻¹), alkalinity (65.0 \pm 6.0 mgL⁻¹), hardness (70.0 \pm 4.0 mgL⁻¹) and ammonia (<0.02 mgL⁻¹) were maintained within narrow ranges.

Clove oil (Micro Fine Chemicals, India) and benzocaine (HiMedia Laboratories Pvt. Ltd. Mumbai) were used as anesthesia. Clove oil and benzocaine barely soluble in water, dissolved with 95% ethanol at 1: 10 ratio (clove oil: ethanol) to prepare stock solution containing 100 mg ml/L (Sindhu and Ramachandran, 2013; Yildiz *et al.*, 2013); 100 g of benzocaine was dissolved in 1 L of 95% ethanol by following Pramod *et al.* (2010).

Experimental design

The optimum concentration of clove oil (50μ l) and benzocaine (30μ l), were determined in our previous study, transferred separately into the polyethylene bag (Low Density Polyethylene - LDPE) containing 1L water. Ten fish were transferred into the each polyethylene bag. It was then inflated with medical grade oxygen and the top of the bag was tied and made airtight. Each bag was then placed together in a Styrofoam box for thermal insulation for preventing sudden changes of temperature in the transport water. A control group without anaesthetic was also similarly maintained. For haematological analysis, blood was collected by caudal severance (Pirhonen and Schreck, 2002).

Six trials were performed for each parameter using different individual fish.After collecting blood for haematological analysis, gills and liver were dissected for histological study. The factors used to evaluate the hematological profile included hemoglobin (HB), total plate count (TC), erythrocyte (RBC), Mean Corpuscular Volume (MCV), mean corpuscular hemoglobin (MCH), mean corpuscular hemoglobin concentration (MCHC) and packed cell volume (PCV). All analysis was conducted after 10 minutes and 24 hours of the simulated transportation (Velíšek and Svobodová, 2006). The degree of expression of histological changes in gill and liver tissues and haematological parameters which monitored at 10 min and 24 hr after the simulated transportation of H. *fasciata* (Melon barb).Which distinguished between the control fish group and anesthetic treatments.

Statistical analysis

Statistical analyses were carried out using SPSS 19.0 for Windows. All data were subjected to a one-way analysis of variance (ANOVA) to determine differences in treatments. All data are analysed with Duncan new multiple range test and stated as mean values \pm standard deviation (SD). Significant differences were considered at *P*<0.05 levels among the groups.

Results and discussion

Haematological indices

Average number of erythrocyte count (RBC) during the simulated transportation of nonanaesthetised group detected as $0.86\pm0.01\times10^6$ /mm³ (after 10 min) and it significantly decreased (*P*<0.005) to $0.82\pm0.01\times10^6$ /mm³ after 24 hr (Table 1).

Table 1. Effects of clove oil and benzocaime anesthesia on hematological indices in *H. faciata*. Data are presented as mean \pm SD, n=252.

	Control		Clove oil		Benzocaine	
Time	10 m	24 h	10 m	24 h	10 m	24 h
RBC	0.86 ± 0.01^{e}	0.82 ± 0.01^{d}	0.59 ± 0.02^{a}	0.61±0.01 ^a	0.74 ± 0.02^{b}	$0.77 \pm 0.02^{\circ}$
TC	3.85 ± 0.10^{b}	$4.10 \pm 0.23^{\circ}$	3.40 ± 0.16^{a}	6.81 ± 0.23^{d}	3.75 ± 0.18 b	3.46 ± 0.21^{a}
HB gm%	7.75 ± 0.24^{e}	6.98 ± 0.14^{b}	6.48 ± 0.11^{a}	6.55 ± 0.18^{a}	6.46 ± 0.25^{a}	7.08 ± 0.24^{b}
PCV %	$20.85 \pm 0.93^{\circ}$	18.39±0.68ª	18.60 ± 1.12^{ab}	19.48 ± 1.69^{abc}	20.31 ± 1.24^{bc}	22.52 ± 2.13^{d}
MCV fl	232.29 ± 2.50^{b}	227.10±1.22 ^a	315.21±1.46 ^e	314.21 ± 1.53^{e}	271.98±1.63°	285.60 ± 0.68^{d}
MCH gm%	89.57 ± 1.96^{b}	86.80±1.03ª	108.13 ± 1.00^{d}	106.13±0.93 ^c	86.88 ± 0.84^{a}	89.28 ± 1.56^{b}
MCHC %	38.30±1.29°	38.23±0.89°	35.43 ± 0.76^{b}	33.86 ± 2.57^{b}	31.46±0.89ª	31.91 ± 1.01^{a}

Values of each anaesthetic in the same rows with different superscript indicates, they are significantly different (P<0.05).

Similar result of armoured cat fish (*Hypostomus paulinus*) to be between 0.66-2.01 x10⁶mm⁶ (Satake *et al.*, 1986). It was lower than healthy rainbow trout (*Onchorynchus mykiss*) (Kocabatmaz and Ekinge, 1984; Atmanalp *et al.*, 2002) and *Tilapia zilli*

(1.8x10⁶mm⁶) Ezzat *et al.* (1974). RBC count was 1.00 x10⁶mm⁶ in *H. punctatus* (Torres *et al.*, 1986), and 4.09 x10⁶mm⁶ in *Anabas testudineus* (Santhakumar *et al.*, 1999) and higher than cultured *H. regain* 0.69 x10⁶mm⁶ reported by Favaretto *et al.* (1978).

In the study, after 10 min of benzocaine exposure erythrocyte ($0.59\pm0.02\times10^6/\text{mm}^3$) was detected and it was significantly increased after 24 hr ($0.74\pm0.02\times10^6/\text{mm}^3$). At the same time, there was no significance difference detected in clove oil anaesthesia. Compared with control group, clove oil and benzocaine anaesthesia suppressed the erythrocyte count during the exposure time in *H*. *fascita*. Erythrocyte count of non anaesthetised *H. fasciata*, increased after 10 min and it return back to normal range after 24 hr, whereas increasing erythrocyte value with increasing time of simulated transportation were observed in clove oil and benzocaine. Similar observation is made Velisek *et al.* (2006) in bull head (*Siluris glanis*). Decreasing erythrocyte count was reported in rainbow trout (Velisek *et al.*, 2005) and brown trout (*Samo trutta*) (Arzu and Atamanalp, 2010) when practised with clove oil.

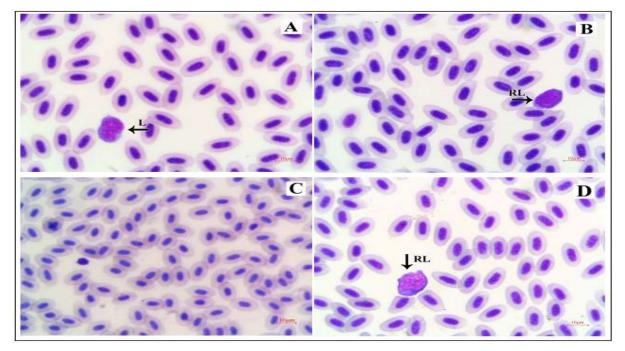

Fig. 1. The morphological studies of *H. fasciata* blood corpuscles after 10 min and 24 hr later in clove oil (A and B) and benzocaine (C and D) anaesthesia. Giemsa stain; 1000x magnification.

Leukocyte count in the control group of *H. fasciata* showed significant increase (P<0.00) with increasing time of exposure. The values were concordant with the results of Kocabatmaz and Ekingen (1984) and Atamanalp *et al.* (2002) in rainbow trout (*O. mykiss*) Arzu and Atamanalp (2010) reported leukocyte count in control group of rainbow trout (4.033±0.30 x10³mm³) and brown trout (3.86±0.25 x10³mm³).

Mean leukocyte (TC) count in the blood samples of *H*. *fasciatus* significantly increased (P< 0.00) with exposure time in clove oil. It was detected right after 10 min of experiment in the clove oil anaesthesia as 3.40±0.16x10³mm³and maximum was

6.81±0.23x10³mm³at 24 h later, whereas, benzocaine anaesthesia reduces the leukocyte production than clove oil and control group. It was observed as3.75±0.18x10³mm³ after 10 min and it significantly reduces to 3.46 ± 0.21 x10³mm³. There was no significant difference (*P*>0.00) detected between the leukocyte value observed after 10 min of control and benzocaine exposure. The value is found similar to the values Kocabatmaz and Ekingen (1984) found for rainbow trout, Arzu and Atamanalp (2010) found in brown trout. Van Vuren and Hattingh (1978) found for common carp (*Cyprinus carpio*) and Das and Mukherjee (2003) for Indian carp (*Labeo rohita*). Clove oil anaesthesia reduces the haemoglobin countin *H. fasciata*than the simulated transportation of control group. Haemoglobin value detected after 10 min was 6.48 ± 0.11 gm% and it was not significantly different with the value (6.55 ± 0.18 gm%) detected after 24 hr. Benzocaine anaesthesia leads to increase

haemoglobin value from 10 min (6.46 ± 0.25 gm%) of exposure to 24 hr (7.08 ± 0.24 gm%).Similar result was reported by Weinert *et al.* (2015) in Nile tilapia (*Oreochromis niloticus*). Adámek *et al.* (1993) also reported the increase of Hb count in common carp (*C. carpio*) in 2-phenoxyethanol anaesthesia.

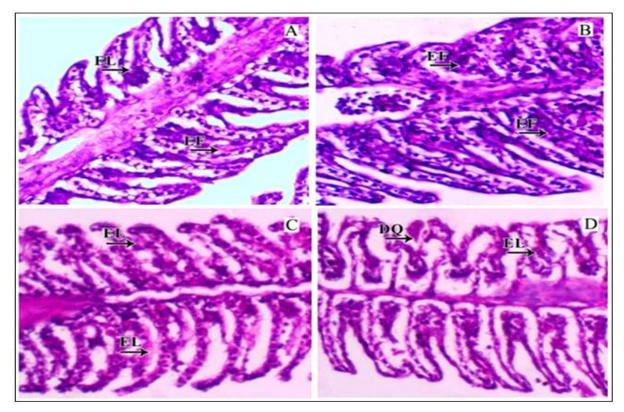

Fig. 2. Sagittal section through the gills of *H. fasciata* after 10 min and 24 hr of exposure on clove oil (A and B) and benzocaine (C and D) H&E stain; 400x magnification.

At the same time, PCV value (19.48 ± 1.69) obtained from clove oil after 24 hr significantly not different from the value obtained from control group (18.39 ± 0.68) . These values shows compatibility with the value of Arzu and Atamanalp (2010) found for brown trout (23.0±2.12) and rainbow trout (19.0 ± 2.04) and Kocabatmaz and Ekingen (1984) and Atamanalp *et al.* (2002) reported 28.0 ± 0.08 for healthy trout.

Comparing between the control group of both clove oil and benzocaine showed the increase in the PCV value in *H. fasciatus*. Same result was observed in rainbow trout compare with their control group (Arzu and Atamanalp, 2010). PCV value observed in clove oil and benzocaine treatments was more or less similar with the result of Arzu and Atamanalp (2010) reported in rainbow trout (19.0 \pm 2.04) and brown trout (23.0 \pm 2.12) respectively.

Highest MCV values observed in clove oil anaesthesia after 10 m (315.21 \pm 1.46 fl) and 24 h later (314.21 \pm 1.53 fl). In the study with clove oil; Velisek *et al.*, (2006) detected MCV values 344.05 \pm 57.67 µm³right after the anesthetics and 339.79 \pm 56.96 µm³ after 24 h in bullhead (*S. glanis*).

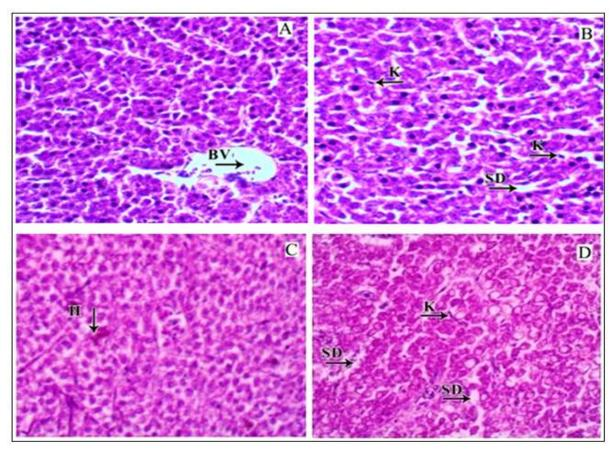

Fig. 3. Section through the liver of melon barbafter 10 min and 24 hr of exposure on clove oil (A and B) and benzocaine (C and D) H&E stain; 400x magnification.

There was no significant difference obtained in the MCV value after 10 min and 24 hr after clove oil exposure. Compared with control group MCV and MCH values are higher in clove oil anaesthesia than benzocaine. It was higher than the values of rainbow trout at 10 min after the application of anesthetics (49.15±11.55 pg) and 24 h later (51.06±9 pg).

When compare with control group, clove oil and benzocaine reduces MCHC values in *H. fasciatus* in both the time periods. There was no significant difference observed between 10 min and 24 hr later in control, clove and benzocaine treatment. Average MCHC value obtained in this study is higher than the values reported by Hasiloglu and Atamanalp (2002) for chub (*Leuciscus cephalus*), Mughal *et al.* (1993) for grass carp (*Ctenopharyngodon idella*), Pages *et al.*, (1995) for bream (*Sparus aurata*), Quentel and Obach (1992) for turbot (*Scophthalmus maximus*), Sandnes *et al.*, (1988) for salmon (*Salmo salar*) and Yamawaki *et al*, (1986) for carp (*C. carpio*). MCH value obtained in *H. fasciatus* is lower than the value observed by Quentell and Obach (1992) for turbot (*S. maximus*).

Morphological studies of blood corpuscles

Morphological studies of blood corpuscles (Fig. 1) of *H. fasciatus* in control and clove oil and benzocaine anaesthesia showed normochromic normocytic cells, no normoblast (Immature blood cells), normal distribution of WBC and adequate lymphocytic platelets where observed. While after 24hr, benzocaine treatment noticed with the presence of reactive lymphocytes (Fig 1 D).

Reactive lymphocyte or immunocyte are antigenitically stimulated lymphocytes. Lymphocytes prevail in the defence mechanisms of fish. Under stress, lymphocytes may present in inflammation (Iwama and Nakanishi, 1996) and may mediate against different abuses. Lymphocyte is a type of white blood cells which involves in the defence mechanisms in fish. Under stress, lymphocytes may present in inflammation (Iwama and Nakanishi, 1996) and may mediate against different abuses.

Histopathological changes in gills and liver

Histopathological changes have been widely used as biomarkers for evaluating degree of pollution or toxic effect with the habitat of an organism. Limited studies are available on histopathology as biomarker in anaesthetic treatments.

Histopathological studies of *H. fasciata* gill revealed that in control fish, without anesthetics, no histopathological changes were observed. In clove oil treated fish (Fig. 2. A), epithelial lifting (EL) and epithelial fusion (EF) were observed after 10 m of simulated transportation and complete fusion of secondary gill lamellae (EF) were noticed after 24 h exposure (Fig 2. B.).In benzocaine treated fish gill after 10 min (Fig. 2. C) showed epithelial lifting (EL) and after 24 h (Fig. 2. D) of simulated transportation epithelial lifting (EL) associated with desquamation (DQ) of respiratory epithelium were observed.

Epithelial lifting may be due to direct deleterious effect of the anesthetics. Schmidt *et al.* (1999) observed epithelial cell lifting in brown trout, *S. trutta* in diluted sewage plant effluents exposure. This histological alteration reported by Georgieva *et al.*, (2014) in Common Carp (*C. carpio* L.) and Osman (2012) in Nile tilapia, *O. niloticus*. Separation and lifting up of the epithelium might be defense response of the fish (Ramesh, 1994; Van Heerden *et al.*, 2004) in response with surrounding environment. Such cellular damage can increase the water-blood diffusion distance (Ingersoll *et al.*, 1990) and it adversely affect the gas exchange and ionic regulation.

In the present study, other histopathological alterations observed on the gills of test species are desquamation and epithelial fusion. This type of changes occurs as defense mechanism and thus decreases the respiratory area (Poleksic and Mitrovic-Tutundzic, 1994; Van Heerden *et al.*, 2004) in order to increase water-blood diffusion distance. These alteration also found in fish exposed in some other pollutants (Randi *et al.*, 1996; Osman, 2012).

No histopathological changes were noticed in the liver of control fish during the simulated transportation. Mild haemorrhage was observed after 10 m of benzocaine treatment (Fig. 3. C). After 24 h of clove oil and benzocaine treatment (Fig. 3. B & D) the presence of kupffer cells (K) and mild sinusoid dilation (SD) were noticed.

The result of the present investigation on histopathological changes on gills and liver revealed that the effect of clove oil on fish gills were comparatively higher than benzocaine treatment. While, benzocaine anaesthesia moderately affected on the liver of H. fasciata.

In liver structure, mild histopathological alteration was observed in test species exposed to all anesthetics, these alterations may due to defensive response with additives in external environment such as anesthetics.

Hepatocytes, the main parenchymal tissue of the liver and the extracellular space includes sinusoids and kupffer cells are seen in the present study. Lateral nucleus of hepatocytes was noticed by Aliakbar *et al.* (2015) in MS-222 treatment. In the present study, sinusoid dilation was the common histological alteration observed in liver tissues of each specimen. Dilation rate may increase with prolonged exposure (Aliakbar *et al.*, 2015).

In a study on the liver of Siberian sturgeons 24 h after MS-222 anesthesia noticed with congestion of sinusoid capillaries (Gomulka *et al.*, 2008). Osman (2012) reported severe sinusoid dilation with other alteration in Nile tilapia *O. niloticus* in a study to assess the impacts of river Nile pollution.

The result of the present investigation on histopathological changes on liver revealed that the effect of benzocaine on fish liver tissues were comparatively higher than clove oil treatments. Results of the present study suggest that the use of anaesthetics at acceptable dose does not causes irreversible damage in the test fishes and the literatures are also supported the same. All the histopathological alterations such as epithelial lifting, fusion and desquamation in gills and sinusoid dilation in the liver of three test species observed in the study were time and dose dependent. Severe alteration may occur due to prolonged exposure or higher dose and the values determined in the present study suggest that, internal organs and tissues of melon barb are not altered by clove oil and benzocaine anaesthetics dose.

Conclusion

Our present study contributes to increase knowledge on *H. fasciata* analysed with clove oil and benzocaine anaesthesia for proper and stress less transportation. We experienced with the optimal concentration of clove oil and benzocaine does not lead to significant effects on the haematological and histological indices in *H. fasciata*. The optimal concentration of clove oil and benzocaine anaesthesia reduces stress and are safe for transportation of *H. fascita*.

Acknowledgement

This research was carried out with the financial support provided by Kerala State Welfare Department, Government of Kerala. Thanks to anonymous reviewers for their valuable criticism which help us to improve the quality of manuscript.

References

Adamek Z, Fasic K, Paul K, Lamasic M. 1993. The effect of 2-phenoxyethanol narcosis on blood of young carp (*Cyprinus carpio* L.). Veterinary Archives **63**, 245-250.

Aliakbar Y, Hadideh Narges J. 2015. Determination of MS222 Anesthetic Dose and Its Effect on Liver and Kidney Tissues of *Barbus grypus*. 2nd Int'l Conference on Advances in Environment, Agriculture and Medical Sciences (ICAEAM'15), June 11-12, Antalya (Turkey). **Anver Celik E.** 2004. Blood chemistry (electrolytes, lipoprotein and enzymes) values of black scorpion fish (*Scorpaena porcus* 1758) in the Dardanelles, Turkey Journal of Biological Sciences **4**, 716–719. http://dx.doi.org/10.3923/jbs.2004.716.719

Arzu U, Atamanalp M. 2010. The effects of natural (clove oil) and synthetical (2-Phenoxyethanol) anaesthesia substances on hematology parameters of Rainbow trout (*Oncorhyncus mykiss*) and Browntrout (*Salmo trutta fario*). Journal of Animal and Veterinary Advances **9(14)**, 1925-1933. http://dx.doi.org/10.3923/javaa.2010.1925.1933

Atamanalp M, Yanik T, Haliloglu HI, Aras MS. 2002. Alterations in the hematological parameters of rainbow trout, *Oncorhynchus mykiss*, exposed to cypermethrin. Israeli Journal of Aquaculture - Bamidgeh **54(3)**, 99-103.

Atamanalp M, Yanik T. 2003. Alterations in Hematological Parameters of Rainbow Trout (*Oncorhynchus mykiss*) Exposed to Mancozeb, Turkish Journal of Veterinary and Animal Science **27**, 1213-1217.

Atkinson J, Judd FW. 1987. Comparative haematology of *Lepomis microlophus* and *Cichlosoma cyanogutatum*. Copeia **12**, 230-237.

Blaxhall PC, Daisley KW. 1973. Routine Haematological Methods for Use with Fish Blood. Journal of Fish Biology 5, 771-781. http://dx.doi.org/10.1111/j.10958649.1973.tb04510.x

Bolasina SN. 2006. Cortisol and hematological response in Brazilian codling, *Urophycis brasiliensis* (Pisces, Phycidae) subjected to anesthetic treatment. Aquaculture International **14**, 569–575. http://dx.doi.org/10.1007/s10499-006-9055-0.

Das BK, Mukherjee SC. 2003. Toxicity of cypermethrin in *Labeo rohita* fingerlings: Biochemical, enzymatic and haematological consequences. Comparative Biochemistry and Physiology Part C: Toxicology and Pharmacology 134, 109-121. **Ezzat AA, Shabana MB, Farghaly AM.** 1974. Studies on the blood characteristics of *Tilapia zilli* (Gervais) I. Blood cells. Journal of Fish Biology **6**, 1-12. http://dx.doi.org/10.1111/j.10958649.1974.tb04516.x.

Favaretto ALV, Sawaya P, Petenusci SO, LopesRA.1978.Hematologiado Cascudoplecostomus regani.I., Serie vermelha.Biologica 4:12-17.

Georgieva E, Stoyanova S, Velcheva I, Yancheva V. 2014. Histopathological alterations in common carp (*Cyprinus carpio* L.) gills caused by thiamethoxam. Brazilian Archives of Biology and Technology **57(6)**, 991-996.

http://dx.doi.org/10.1590/S1516-8913201402582.

Gomulka P, Wlasow T, Velı's'ek J, Svobodova' Z, Chmielinska E. 2008. Effects of eugenol and MS-222 anaesthesia on siberian sturgeon acipenser baerii Brandt. Acta Veterinaria Brno 77, 447–453.

https://doi.org/10.2754/avb200877030447

Hasiloglu, Atamanalp. 2002. Demirdoven baraj golu (Erzurum) tatlisu kefali (*Leuciscus cephalus*) populasyonu hematolojik parameterlerinin belirlenmesi. OMU Zir, Fak, Der 17, 34-38.

Hicks B. 1989. Anaesthetics: sweet dreams for fragile fish. Canadian Aquaculture **89**, 29-31.

Hoseini SM, Ghelichpour M. 2011. Efficacy of clove solution on blood sampling and hematological study in Beluga, *Huso huso* (L.). Fish Physiology and Biochemistry **38**, 493-498.

http://dx.doi.org/10.1007/s10695-011-9529-5

Hoseini SM, Hoseini SA, Jafar-Nodeh A. 2011. Serum biochemical characteristics of Beluga, *Huso huso* (L.), in response to blood sampling after clove powder solution exposure. Fish Physiology and Biochemistry **37**, 567–572.

http://dx.doi.org/10.1007/s10695-010-9458-8

Ingersoll CG, Sanchez DA, Meyer JS, Gulley DD, Tietge JE. 1990. Epidermal response to pH, aluminum and calcium exposure in brook trout (*Salvelinus fontinalis*) fry. Canadian Journal of Fisheries and Aquatic Science **47**, 1616-1622.

Iwama G, Nakanishi T. 1996. The fish immune system. London; Academic Press, 380 p.

Iwama GK, McGeer JC, Pawluk MP. 1989. The effects of five fish anaesthetics on acid-base balance, hematocrit, cortisol and adrenaline in rainbow trout. Canadian Journal of Zoology **67**, 2065-2073.

Khoshnood Z, Khodabandeh S, Mosafer S, Khoshnood R. 2010. Effects of Cortisol on Gill Chloride Cells in Persian Sturgeon, Acipenser persicus, Fry. Yakhteh **11(4)**, 424-431.

Kocabatmaz M, Ekingen G. 1984. Standardization of haematological methods and taking blood from various fish species. Journal of Nature Sciences **2**, 149-159.

Kristan J, Stara A, Turek J, Policar T, Velisek J. 2012. Comparison of the effects of four anaesthetics on haematological and blood biochemical profiles in pikeperch (*Sander lucioperca* L.). Neuroendocrinology Letter **33**(Suppl. 3), 66–71.

Meyer TR, Hendricks JD. 1985. Histopathology. In: Rand G.M., Petrocelli S.R. (Eds.): Fundamentals of Aquatic Toxicology. Methods and Applications. Hemisphere Publishing Corp, Washington, DC. 283 P.

Mughal AL, Iqbal MJ, Shakoori AR. 1993. Toxicity of short term exposure of sublethal doses of a synthetic pyrethroid, fenvalerate, on the Chinese grass carp, *Ctenopharyngodon idella*. Proceeding of the Seminar Aquaculture Development in Pakistan, 49-74. **Osman AGM, Khaled Y, Abuel-Fadl, Werner Kloas.** 2012. In situ evaluation of the genotoxic potential of the river Nile: II. Detection of DNA strand-breakage and apoptosis in *Oreochromis niloticus niloticus* (Linnaeus, 1758) and *Clarias gariepinus* (Burchell, 1822) Mutation Research/Genetic toxicology and Environmental Mutagensis **747**, 14–2 P.

http://dx.doi.org/10.1016/j.mrgentox.2012.02.013

Pages T, Gomez E, Suner O, Viscor G, Tort L. 1995. Effects of daily management stress on haematology and blood rheology of the gilthead seabream. Journal of Fish Biology **46**,775-786.

Pirhonen J, Schreck CB. 2002. Effects of anesthesia with MS-222, clove oil and CO2 on feed intake and plasma cortisol in steelhead trout (*Oncorhynchus mykiss*). Aquaculture **222**, 189-201. http://dx.doi.org/10.1016/S0044-8486(02)00624-5

Poleksic V, Mitrovic-tutundizic V. 1994. Fish gills monitor of sublethal and chronic effect of pollution. In Sublethal and Chronic Effects of Pollutants on Fresh Water Fish, Muller, R. & Lloyd, R. (Eds.). United Nations: Fishing News Books 339–352.

Pramod PK, Ramachandran A, Sajeevan TP, Thampy S, Pai SS. 2010. Comparative efficacy of MS-222 and benzocaine as anaesthetics under simulated transport conditions of a tropical ornamental fish *Puntius filamentosus* (Valenciennes). Aquaculture Research **41**, 309-314.

http://dx.doi.org/10.1111/j.1365-2109.2009.02333.x

Quentel C, Obach A. 1992. The cellular composition of the blood and haematopoietic organs of turbot *Scophthalmus maximus* L. Journal of Fish Biology **41**, 709-716.

http://dx.doi.org/10.1111/j.10958649.1992.tb02700.x

Randi AS, Monserrat JM, Rodriguez EM, Romano EL. 1996. Histopathological effects of cadmium on the gills of the freshwater fish, Macropsobrycon uruguayanae Eigenmann (Pisces, Atherinidae). Journal of Fish Diseases **19**, 311-322. http://dx.doi.org/10.1046/j.1365-2761.1996.do1-.x. **Reddy PM, Bashamohideen M.** 1989. Fenvalerate and cypermethrin induced changes in the haematological parameters of *Cyprinus carpio*. Acta Hydrochimica Hydrobiologica **17**, 101-107. http://dx.doi.org/10.1002/aheh.19890170116.

Sandnes K. Lie Ø, Waagbø R. 1988. Normal ranges of some blood chemistry parameters in adult farmed Atlantic salmon, *Salmo salar*. Journal of Fish Biology 32(1), 129–136.

http://dx.doi.org/10.1111/j.10958649.1988.tb05341.x

Santhakumar M, Balaji M, Ramudu K. 1999. Effect of sublethal concentrations of monocrotophos on erythropoietic activity and certain hematological parameters of fish *Anabas testudineus* (bloch). Bulletin of Environmental Contamination and Toxicology **63**, 379-384.

Satake T, Nuti-Sobrinho A, Paula-Lopes OV, Lopes RA, Dos Santos HSL. 1986. Haematological study of brazilian fish. III. Blood parameters in armored catfish *Hypostomus paulinus* İherıng 1905 (Pisces, Loricariidae). Ars Vet 2, 179-183.

Schalm OW, Jain NC, Carrol EJ. 1975. Veterinary Haematology. 3rd Edn., Lea and Febiger Publication, Philadelphia, 807-807 P.

Schmidt H, Bernet D, Wahli T, Meier W,

Burkhardt-Holm P. 1999. Active biomonitoring with brown trout and rainbow trout in diluted sewage plant effluents. Journal of Fish Biology **54**, 585–596. http://dx.doi.org/10.1111/j.10958649.1999.tb00637.x

Sindhu MC, Ramachandran A. 2013. Acute toxicity and optimal dose of clove oil as anaesthetic for blue hill trout *Barilius bakeri* (Day). Fishery Technology **50**, 280-283.

Summerfield RC, Smith LS. 1990. Anesthesia, surgery and related tecniques. In: Schreck CB, Moyle PB, Eds. Methods in Fish Biology. Bethesda. American Fisheries Society 213-272.

Torres FIP, Moura EG, Nascimento CCA, Jr. Contaifer, Ramos CF, Pimenta MA, Torres EB. 1986. Parametros bioquimicos e hematologicos de cascudos (*Hypostomus punctatus*). Ciencia Cultura **38**, 825-830.

Van Heerden D, Vosloo A, Nikinmaa M. 2004. Effects of short-term copper exposure on gill structure, methallothionein and hypoxia-inducible factor-1 α (HIF-1 α) levels in rainbow trout (*Oncorhynchus mykiss*). Aquatic Toxicology **69(3)**, 271-280.

Van Vuren JHJ, Hattingh J. 1978. A seasonal study of the haematology of wild freshwater fish. Journal of Fish Biology**13**, 305-313.

http://dx.doi.org/10.1016/j.aquatox.2004.06.002

Velisek J, Stara A, Li ZH, Silovska S, Turek J. 2011. Comparison of the effects of four anaesthetics on blood biochemical profiles and oxidative stress biomarkers in rainbow trout. Aquaculture **310**, 369–375. http://dx.doi.org/10.1016/j.aquaculture.2010.11.010

Velisek J, Svobodova Z, Piackova V, 2007. Effects of phenoxyethanol anaesthesia on haematological profile of Common Carp (*Cyprinus carpio*) and Rainbow Trout (*Oncorhychus mykiss*). Acta Veterinaria Brono **76**, 487- 492. https://doi.org/10.2754/avb200776030487

Velisek J, Svobodova Z, Piackova V, Groch L, Nepejchalova L. 2005a. Effects of clove oil anaesthesia on common carp (*Cyprinus carpio* L.) Veterinární medicína **50**, 269-275.

Velisek J, Svobodova Z, Piackova V. 2005b. Effects of clove oil anaesthesia on rainbow trout (*Oncorhynchus mykiss*) Acta Veterinaria Brono 74, 139-146.

https://doi.org/10.2754/avb200574010139.

Velíšek J, Svobodová Z. 2004a. Anaesthesia of common carp (*Cyprinus carpio* L.) with 2phenoxyethanol: Acute toxicity and effects on biochemical blood profile. Acta Veterinaria Brono **73**, 247-252.

http://dx.doi.org/10.2754/avb200473020247.

Velíšek J, Svobodová Z. 2004b: Anaesthesia of rainbow trout (*Oncorhynchus mykiss*) with 2phenoxyethanol: acute toxicity and effects on biochemical blood profile. Acta Veterinaria Brono **73**, 378-384.

https://doi.org/10.2754/avb200473030379.

Velíšek J, Wlasow T, Gomulka P, Svobodová Z, Novotný L, Ziomek A. 2006. Effects of clove oil anaesthesia on European Catfish catfi sh (*Silurus glanis* L.). Acta Veterinaria Brono **75**, 99-106. http://dx.doi.org/10.2754/avb200675010099.

Weinert NC, Julieta V, Ádson C, Rozyanne RA, Aldo CO, Cláudio RSM, Mere ES, 2015. Hematology of Nile tilapia (*Oreochromis niloticus*) subjected to anesthesia and anticoagulation protocols. Semina: Ciências Agrárias, Londrina **36(6)**, 4237-4250.

http://dx.doi.org/10.5433/16790359.2015v36n6Supl 2p4237.

Xavier Ramesh M, Patterson Edward JK,

Ayyakkannu K. 1994. Experimental culture of *Chicoreus virgineus* (Roding, 1798). Phuket Marine Biological Center Special Publication. **13**, 99-102.

Yamawaki K, Hashimoto W, Fujii K, Koyama J, Ikeda Y, Ozaki H. 1986. Hemochemical changes in carp exposed to low cadmium Concentrations. Bulletin of the Japanese Society of Scientific Fisheries **52**, 459-465.

Yildiz M, Kayim M, Akin S. 2013. The anesthetic effects of clove oil and 2-phenoxyethanol on Rainbow trout (*Oncorhynchus mykiss*) at different concentrations and temperatures, Iranian Journal of Fisheries Science **12(4)**, 947-961.