

International Journal of Biosciences | IJB | ISSN: 2220-6655 (Print), 2222-5234 (Online) http://www.innspub.net Vol. 7, No. 5, p. 100-106, 2015

**RESEARCH PAPER** 

**OPEN ACCESS** 

# Effect of extensive consumption of black pepper on intestinal glands of male rats

Fatma A. Al-Nefeiy

Department of Biology, Faculty of Science, King Abdulaziz University, Jeddah, Saudi Arabia

Key words: Black pepper, Rats, Intestinal glands, Histology, Transmission electron microscopy.

http://dx.doi.org/10.12692/ijb/7.5.100-106

Article published on November 30, 2015

# Abstract

The objectives of the present work was conducted to investigate the effect of oral administration of water extract of black pepper (*Piper nigrum*) on intestinal glands of male rats. Rats were divided randomly into two groups, Group I: control group, Group II: black pepper group, treated with 500 mg / kg black pepper for 12 weeks. The microscopic examination of the black pepper treated animals revealed damage and irregular arrangement of duodenal glands, decomposition of duodenal glands inflammatory cells infiltrated, vacuolations with necrotic nuclei. Transmission electron photographs of the duodenal glands showing deformed nuclei and dilated of intercellular spaces, necrotic glandular cells with deformed shape nuclei. Lysis of cell organelles with karyorrhexis nuclei, fragmented with dilatation parts of rough endoplasmic reticulum and mitochondrial destructed also were seen.

\* Corresponding Author: Fatma A. Al-Nefeiy 🖂 dr-fatimanufaei@hotmail.com

## Introduction

There are several reports elucidated that different spice principles form an important role in free radicals scavengers. In the past three decades, it has been experimentally documented that several common spices can exert health beneficial physiological effects (Srinivasan, 2005). The black pepper, Piper nigrumL. (Piperaceae), genus Piper has been used traditionally as spice and preservatives. The black pepper contains small quantities of different compounds such as piperine, capsaicin, carotene and tannic acid. Piper nigrum fruits stimulate the appetite by the aroma. It is a spice used to improve the flavour of foods, preservation of meals and as an essential ingredient in pepper soup. Piperine is a pungent alkaloid present in black and white pepper (Piper nigrum), long used as a spice and preservative.(Rauscher et al., 2000). Many authors reported that Piperine has been demonstrated to protect against oxidative damage by inhibiting free radicals and Reactive oxygen species (ROS) in vitro experiments( Mittal and Gupta, 2000).Oral daily intake of aqueous extract of black pepper seeds play an important role in controlling the level of glucose and lipids and also useful in strengthening the antioxidant potential in diabetic rats induced by alloxan (Kaleem et al., 2005).Red pepper is the mostly used spicy for food throughout the world, especially in Central America, Latin America, Africa and Asia (Nopaintaya and Nye, 1974; Chukwu, 2006). Red pepperis known to be harmful if consumed in excess (Nwaopara et al., 2004; Nwaopara et al., 2007.Red pepper possesses some chemical and pharmacological properties similar to the classes of drugs that are capable of inducing tissue damage (Govindarajan and Sathyanarayana, 1991).Limited research has been reported into the effect ofblack pepper on the histopathology of the intestine. So it makes interesting to study the effect of consumption of black pepper on the histopathology of the intestine. The aim of this study is to evaluate the effect of extensive consumption of Black Pepper On the intestinal glands of male rats.

# Materials and methods

#### Animals and experimental design

Twenty male albino rats (180-220gm) were obtained from the animal house, King Abdulaziz University were used in the present work. Animals were divided randomly into two groups,10 animal for each and each group was putted in a plastic cage. The cages were kept in a room temperature. The animals were fed with a suitable quantity of water and complete diet. Group I: control group, treated with 0.1ml of normal saline. Group II: black pepper group , treated with 500 mg/ kg black pepper daily for 12 weeks.

Animals from control and treated groups were dissected and small pieces of the intestine were quickly removed, then fixed in 10% buffered formaldehyde solution. Following fixation, specimens were dehydrated, embedded, and were cut five microns thickness. Sections were stained with general stain, Haematoxylin and Eosin for histological examinations.

# Transmission electron microscopy

For Transmission electron microscopy, small pieces of intestine were rapidly fixed with 2.5 percent glutaraldehyde with 0.1 M sodium phosphate buffer at 4°C for 3 h, washed in the same buffer at 4°C for 1 h and postfixed in 1 percent osmium tetroxide. The tissues were then dehydrated in graded series of ethyl alcohol (50%-100%). The tissue specimens were embedded in Araldite. Semi-thin and Ultrathin sections were stained with Mg-uranyl acetate and lead citrate for transmission electron microscope (TEM) evaluation.

## Results

# Control group

## Histological structure

The microscopic investigation of the duodenal sections of the control animals (Figs. 1a&b)showed their characteristic layers; serosa, muscularis, submucosa and mucosa. The mucosal layer is the most important absorptive layer, it exhibit numerous evaginations (villi) into the lumen of the gut. The characteristic feature of the duodenum is the Brunner's glands which embedded in the submucosa,

# Int. J. Biosci.

are compound tubular submucosal glands. The glands are covered by epithelium which contains multiple types of cells: enterocytes, goblet cells which are oval or round, with flattened basal nuclei, endocrine cells, Paneth cells at the base of the gland, which are flaskshaped. Brunner's glands secrete mucous secret containing bicarbonate which serves to neutralize the gastric acid.

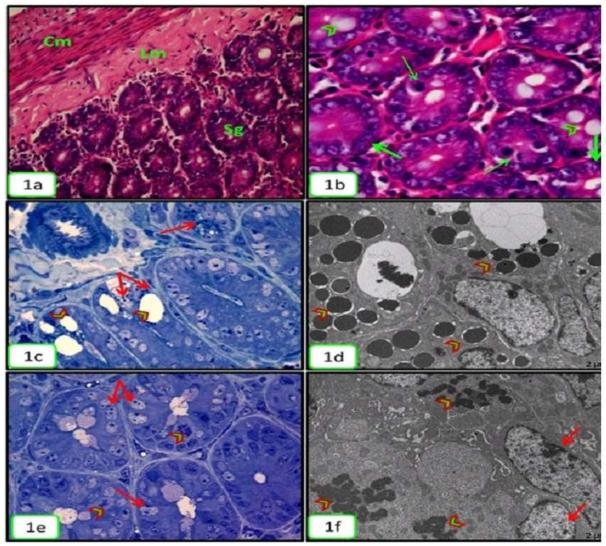

**Fig. 1. (a-f).** Sections of normal duodenal glands. **(a,b):** transverse sections of Brunner's glands **(a)** showing submucosal mucous glands (Sg), circular muscles (Cm), longitudinal muscles (Lm), (H&E; X400). **(b,c )** goblet cells filled with mucus (arrowheads), mitotic cells (thin arrows), Paneth cells (thick arrows),(H&E;X1000; (TB ;X1000. **(d)** part of submucosal gland showing Paneth's cells filled with secretive granules (arrowheads) consist of protein of high electronic density surrounded by a halo of low electronic density of polysaccharide. EM ,X5600. **(e,f)** mitotic cells (arrowheads) in division stages and endocrine cells (arrows) with electronic low density of mitochondria, (TB; X1000; EM ,X 5000.).

# Transmission electron microscopy

Transmission electron microscope (Figs.1d&f) revealed that submucosal glands showing Paneth's cells filled with secretive granules consist of protein of high electronic density surrounded by a halo of low electronic density of polysaccharide. Mitotic cells in division stages and endocrine cells with electronic density low of mitochondria.

## Treated group

The microscopic examination (Figs.2a-f) of the treated animals with black pepper revealed duodenal

# Int. J. Biosci.

glands lysis due to dissociation and necrosis of glandular cells, damage and irregular arrangement of duodenal glands, inflammatory cells infiltrated, macrophages aggregates between the duodenal glands, glandular cells vacuolations with necrotic nuclei, increased paneth cells granules, duodenal pyknosis with aggregated of glandular cells nuclei.

## Transmission electron microscopy

Electron photographs (Figs. 3a-d) of the duodenal

glands tissue of black pepper treated rats showing goblet cells proliferation filled with homogenous granules of mucus, deformed nuclei and dilated of intercellular spaces, necrotic glandular cells with deformed shape nuclei and lysis of cell organelles, pyknosis with karyorrhexis nuclei. Fragmented with dilatation parts of rough endoplasmic reticulum and mitochondrial destructed. proliferation of paneth's cells secretory granules were seen.

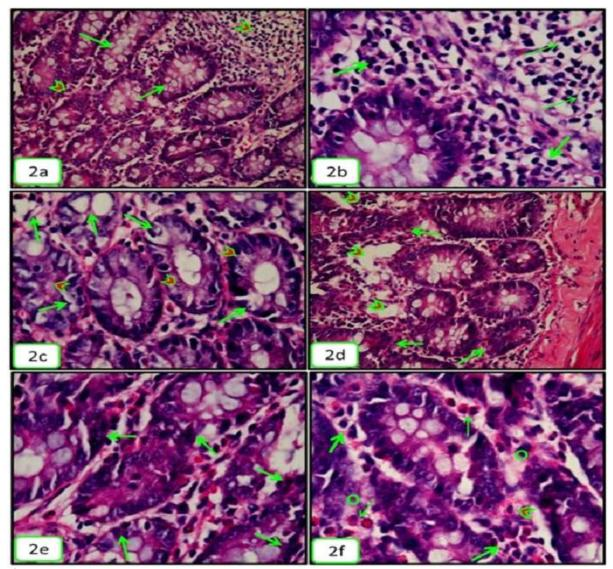

**Fig. 2. (a-f).** Transverse sections of duodenal glands treated with 500 mg/ kg black pepper (H&E); **(a)** glandular goblet cells proliferation (arrows), inflammatory cellsinfiltrated (arrowheads) X400. **(b)** higher magnification of (Fig. a) macrophages aggregates (thick arrows) and lymphocytes (thin arrows) X1000. **(c)** glandular cells vacuolations with necrotic nuclei (arrows), increased Paneth cells granules (head arrows) X1000. **(d)** duodenal glands necrosis (arrows) lead to the glands loss (head arrows) X1000. **(e)** pyknosis with aggregated of glandular cells nuclei (arrows) X1000. **(f)** oedematous (O) with neutrophils (thin arrows), mast cells (head arrow), lymphocytes and macrophages infiltrated (thick arrows) between the duodenal glands X1000.

# Discussion

Several studies have illustrated that various essential spice form have antioxidants activities. The present study indicated that extensive consumption of black pepper. Fruits can cause damage to the intestinal epithelium. This damage includes irregular arrangement of duodenal glands, inflammatory cells infiltrated, glandular cells vacuolations with necrotic nuclei, increased Paneth cells, pyknosis with aggregated of glandular cells nuclei. Researches which has been reported into the effect ofred pepper on the histopathology of the intestine are rare but some researches were done on other organs such as liver, kidney, testis and salivary glands (Durham et al.,1990; Samaranayake et al., 2000; Nwaopara et al., 2007; Chaiyasit et al., 2009). Shahverdi et al., 2013 reported that use of red and black pepper powder on broilers diets cause increase total diameter of small intestinal parts. Use of red and black pepper significantly increased the absorption surface of the duodenum and the ileum. Galib et al., 2011 stated that black pepper has effective role in increasing digestive enzymes acts, weighs gain and chicks dietary by increasing the absorption power.

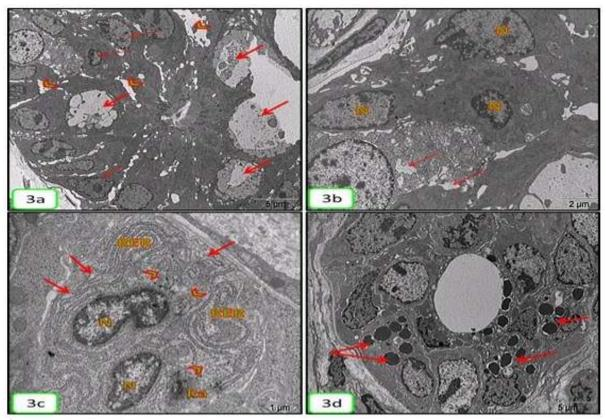

**Figs. 3. (a-d).** Electron photographs of the duodenal glands tissue of 500 mg/ kg treated rats showing; **(a)** goblet cells proliferation, filled with homogenous granules of mucus (thick arrows), deformed nuclei (thin arrows), and dilated of intercellular spaces ( arrowheads); X 2800. **(b)** necrotic glandular cells with deformed shape nuclei (N), and cell organelles lyzed (thin arrows); X5600. **(c)** pyknotic (N), with karyorrhexis (Ka) nuclei of two mitotic cells, fragmented with dilatation (arrows) of parts of rough endoplasmic reticulum (RER), and mitochondrial destructed (arrowheads);X11000. **(d)** proliferation of paneth's cells secretory granules (arrows); X3500.

They also found that when the broiler chicks fed supplemented diets with hot pepper , this can improve feed ratio. This may be due to its effect on digestion, absorption and anti-microbial properties. Oral supplementation with piperine can reduce DNA damage . It can induce apoptosis in B(a) p-induced lung carcinogenesis in Swiss albino mice (Selvendiran, *et al.*, 2005). Vijayakumar, *et al.*, 2004

# Int. J. Biosci.

studied the effect of supplementation of lower doses of black pepper on tissue lipid peroxidation and antioxidants enzymes in rats and they stated that these spices can reduce oxidative stress resulting from high-fat diet-induced. Khajuria , *et al.*, 2002 demonstrated that piperine with high doses affected obvious changes in the ultra-structure of intestinal epithelium such as increasing the length of the microvilli.

## Conclusion

It can be concluded that while black pepper is may be useful as a spice and in treatment of several diseases, it can be toxic in high doses.

#### Acknowledgement

We would like to thank Deanship of Scientific Research (DSR), King Abdulaziz University, Jeddah, for their kind help and providing the necessary facilities for the preparation of the paper. This work would not have been possible without the generous assistance of DSR.

#### References

**Khajuria1 A, Thusu N, Zutshi U.** 2002. Piperine modulates permeability characteristics of intestine by inducing alterations in membrane dynamics: Influence on brush border membrane fluidity, ultrastructure and enzyme kinetics. Phytomedicine **9**, 224–231.

Chaiyasit K, Khovidhunkit W, Wittayalertpanya S. 2009.Pharmacokinetic and the effect of capsaicin in Capsicum frutescens on decreasing plasma glucose level. J. Medical. Association. Thailand **92**, 108-113.

**Chukwu LO**, 2006. Histophysiological and basal metabolic responses of albino rat, Rattusnorvegicus (L) exposed to aqueous pepper extracts. African Journal of Biotechnolgy **5**, 1279-1283.

**Durham SK, Brouwer A, Barelds RJ.** 1990. Comparative endotoxininducedhepatic injury in young and aged rats. Journal of Pathology **162**, 341-

#### 349.

**Galib AM, AL-Kassie, Akhil M, Mohseen Raghad A, Abd-AL-Jaleel.** 2011.Odification of productive performance and physiological aspects of broilers on the addition of a mixture of cumin and turmeric to the diet. Research opinion in Animal and veterinary Sciences **1(3)**, 169-173.

**Govindarajan VS, Sathyanarayana MN.** 1991. Capsicum production, technology, Chemistry and quality. Part V. Impact on physiology, pharmacology, nutrition and metabolism: structure, pungency, painand desensitization sequences. Crit. Rev. Food Science. Nutrition **29**, 435–474.

Kaleem M, Sheema Sarmad H, Bano B. 2005. Protective effects of *Piper nigrum* and *Vincarosea* in alloxan induced diabetic rats. Indian Journal of Physioogy and Pharmacology **49(1)**, 65-71.

Mittal R, Gupta RL. 2000. In vitro antioxidant activity of piperine. Methods and Findings in Experimental and Clinical Pharmacology **22**, 271-274.

**Nopaintaya W, Nye SW.** 1974. Duodenal mucosal response to thepungent principle of Hot pepper (capsaicin) in rat: light and Electron microscopic study. Toxicology and applied pharmacology **30**, 149-161.

Nwaopara AO, Anyanwu LC, Oyinbo CA, Anaikot IC. 2004. Thehistological changes In pancreas of Wister rats fed with dietscontaining Yaji (Local meat sauce). Journal Experimental Clinical. Anatomy **3**, 44-47.

**Nwaopara AO, Odike MAC, Inegbenebor U, Adoye MI.** 2007. The combined effects of excessive consumption of ginger, clove, red pepper and black pepper on the histology of the liver. Pakistan. Journal of Nutrition **6**, 524-527.

Rauscher FM, Sanders RA, Watkins JB 3rd. 2000. Effects of piperine on antioxidantpathways in

tissues from normal and streptozotocininduceddiabetic rats. Journal of Biochemistry and Molecular Toxicology **14**, 329-34.

Samaranayake MD, Wickramasinghe SM, Angunawela P, Jayasekera S, Iwai S, Fukushima S. 2000. Inhibition of chemically induced livercarcinogenesis in Wistar rats by garlic (*Allium sativum*). Phytother Research **14**, 564-567.

Selvendiran K, Mumtaz Banu S, Sakthisekaran D. 2005. Oral supplementation of piperine altered phase II enzymes and reduced DNA damage and DNA-protein cross links in B(a)p induced experimental lung carcinogenesis. Mol. Cell Biochemistry 268, 141-147. Shahverdi A, Kheiri F, Faghani M, Rahimian
Y, RafieeA. 2013. The effect of use red pepper (*Capsicum annum* L) and black pepper (*Piper nigrum* L) on performance and hematological parameters of broiler chicks. European Journal of Zoological Research, 2(6), 44-48.

**Srinivasan K.** 2005. Role of spices beyond food flavouring:Nutraceuticals with multiple health effects. Food Reviews International **21**, 167–188.

**Vijayakumar RS, Surya D, Nalini N.** 2004. Antioxidant efficacy of black pepper (*Piper nigrum* L.) and piperine in rats with high fat diet induced oxidative stress. Redox Reproduction **9**, 105-10.